East African Scholars Journal of Medical Sciences

Abbreviated Key Title: East African Scholars J Med Sci ISSN 2617-4421 (Print) | ISSN 2617-7188 (Online) | Published By East African Scholars Publisher, Kenya

DOI: 10.36349/easms.2019.v02i06.015

Case Report

Urinary Bladder Vasculitis – A Case Report

Dr.Nimmy Andrews¹ and Dr.S.Sankar²

¹Junior resident medical College, Kottayam, Kerala, India ²Professor and Head of the department Dept.of Pathology, Government medical College, Kottayam, Kerala, India

*Corresponding Author Dr.Nimmy Andrews

Abstract: Urinary bladder vasculitis is a rare disease and it can be primary or secondary. Secondary bladder vasculitis is caused by autoimmune diseases and immunodeficiencies. Hence all other causes should be ruled out to diagnose isolated bladder vasculitis. We describe a case of vasculitis presented with lower urinary tract symptoms. This arouses strong clinical suspicion of malignancy. But histopathologic examination showed vasculitis and patient was started on steroids and he is doing well. So diagnosis of this entity is important as it determines the management of patient. **Keywords:** Urinary bladder, vasculitis.

INTRODUCTION

Isolated urinary bladder vasculitis is a rare disease. The main etiologies considered are autoimmune diseases and infections. Clinical symptoms of patient arouse strong suspicion about malignancy or chronic infections (Becker, A. et al., 2008). Hence biopsy is mandatory as the treatment is mainly with systemic steroids rather than surgical (Katz, D.J. *et al.*, 2005). Always secondary causes for vasculitis should be ruled out to diagnose isolated bladder vasculitis.

CASE PRESENTATION

Sixty one year old male patient presented with lower urinary tract symptoms, suprapubic pain and terminal dysuria for one month duration. There is no history of fever, decreased urine output, pedal edema, loss of weight, appetite or any systemic symptoms. He is hypertensive and dyslipidemic for nine years, diabetic for four years and having coronary artery disease for 8 years and is on relevant medications. There is no history of autoimmune diseases, joint pain or rashes.

On examination, his pulse rate was 78/minute, BP-150/90 mm of Hg.Per abdomen examination was within normal limits. Other systems were also within normal limits. Routine blood and urine investigations were performed. Total leukocyte count was elevated, serum creatinine was 2mg/dl, and ESR was 40mm /1st hour.

NECT-KUB showed bilateral mild perinephric and periureteric fat stranding, bilateral hydroureteronephrosis and ureteric dilatation.USG showed partially distended bladder with diffuse irregular wall thickening and extensive perivesical stranding,? Neurogenic bladder/ chronic infection. Mild prostatomegaly was also present. Gene Xpert MTB/RIF was negative for Mycobacterium Tuberculosis.

Cystoureteroscopy showed contracted urinary bladder; whole of bladder mucosa was inflamed and congested with multiple necrotic areas. Bullous edema and large polypoidal lesions filling the bladder were seen from which multiple biopsies were taken.

Histopathology showed multiple congested and thickened vessels with fibrin thrombi, extravasated RBCs, areas of necrosis, leucocytoclasis and lymphoplasmacytic and neutrophilic inflammation. No granuloma was seen. Final diagnosis was given as ulcerated and necrotic urothelial mucosa with suppuration, edema and vasculitic changes. Advised to rule out autoimmune diseases to exclude secondary causes of bladder vasculitis.

Follow up – patient is doing well with steroids.

Quick Response Code	Journal homepage:	Copyright @ 2019: This is an open-access
	http://www.easpublisher.com/easjms/ Article History Received: 15.05.2019 Accepted: 05.06.2019 Published: 30.06.2019	article distributed under the terms of the Creative Commons Attribution license which permits unrestricted use, distribution, and reproduction in any medium for non commercial use (NonCommercial, or CC-BY-
		NC) provided the original author and source are credited.

OPEN ACCESS



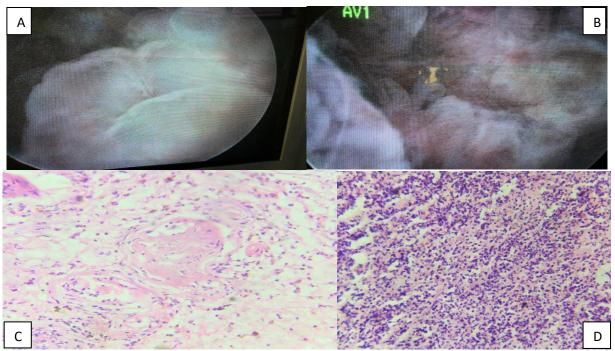

Figures A, B- cystoscopy, C, D H&E 40X

DISCUSSION

Vasculitis of urinary bladder is an extremely rare disease; only 4 cases are reported in literature. Hence the pathologist Pathologist looking the histology showing nonspecific findings like unexplained necrosis and inflammation should keep a potential cause of vasculitis in mind.Secondary causes like polyarteritisnodosa, Churg Strauss syndrome, Wegeners Granulomatosis and Microscopic polyangitis infections are to be ruled out (Fischer, A.H. *et al.*, 1998).

Bladder involvement by vasculitis is by indirect mechanisms like neuropathic bladder, mononeuritis and obstructive uropathy. Literature showed association of bladder vasculitis with Wegener's Granulomatosis and immunodeficiencies.

REFERENCES

- Becker, A., Astroza, G., Quezada, N., Riaño, C., Urrutia, J., & Guzman, S. (2008). Isolated manifestation of necrotizing vasculitis of the bladder: a case report. *Der Urologe. Ausg. A*, 47(10), 1347-1349.
- Katz, D.J., Sengupta, S., & Neigh, R.M. (2005). Isolated vasculitis of the bladder. Urology, 65 (4), 797.
- Hooda, D., Parsons, J., Hooda, S., Nuss, M., & Layne, R. (2011). Isolated bladder vasculitis: a rare presentation of Wegener's granulomatosis. West Virginia Medical Journal, 107(January–February (1), 24-25.
- Fischer, A.H., Wallace, V.L., Keane, T.E., & Clarke, H.S. (1998). Two cases of vasculitis of the urinary bladder: diagnostic and pathogenetic considerations. Archives of Pathology and Laboratory Medicine, 122(October (10), 903–906.